



Images in Hospital Medicine

Chromhidrosis

Sambhawana Bhandari, MD¹, Maun R Baral, MD¹ , Shamima Yeasmin, MD²

¹ Internal Medicine, Danbury Hospital,

² Division of Endocrinology, Department of Medicine, Danbury Hospital

Journal of Brown Hospital Medicine

Vol. 1, Issue 3, 2022

Article Information

Keywords: Chromhidrosis, COVID-19,

Sweat

<https://doi.org/10.56305/001c.37030>

Submitted: May 20, 2022 EST

Accepted: June 24, 2022 EST

Chromhidrosis is a rare sweat gland disorder characterized by the excretion of colored sweat.¹ It can be classified as apocrine, true eccrine, or pseudochromhidrosis.² Apocrine chromhidrosis is characterized by oxidized lipofuscin granules in the apocrine sweat glands whereas eccrine chromhidrosis is secondary to water-soluble pigments excreted in sweat. Pseudochromhidrosis is a condition in which although normal colorless sweat is excreted, it turns into a different color after contact with chromogenic microbial products or extrinsic chemicals.²⁻⁵

A 78-year-old woman with a history of prediabetes on metformin presented to endocrinology clinic 2 days after receiving a booster shot of BNT162b2 (Pfizer, Inc) COVID-19 vaccine. She noticed a grayish tint on her fingernails ([Figure 1](#)) and blue stains on her white pillowcase, washcloth, and sheets ([Figure 2, 3](#)) associated with sweat production. When she removed her clear nail polish, the cotton ball was blue-stained. She had a similar episode after she received a previous dose of the same COVID-19 vaccine. She denied the use of quinines, bisacodyl, rifampin, or coloring substances in her food. There was no history of exposure to heavy metals or symptoms suggestive of fungal infection. She reported this event to the vaccine manufacturer. A skin biopsy was not performed to evaluate for lipofuscin granules. Her symptoms resolved without intervention upon 3 month follow up. Further studies are necessary before making an association between this rare condition and COVID-19 vaccination.

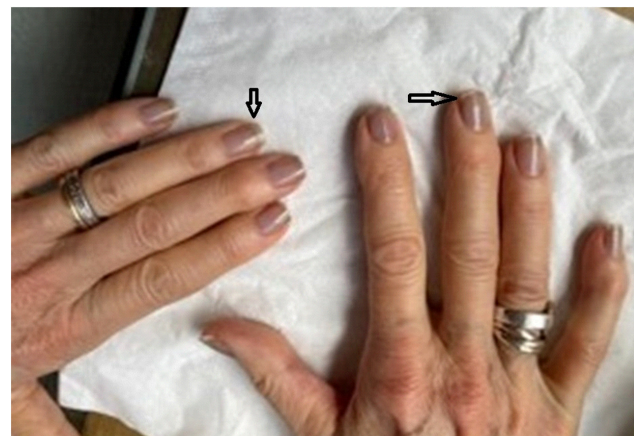

Figure 1. Grayish tint in her nails



Figure 2. Blue-black stain on her washcloth

Corresponding author

Maun R. Baral, MD

Resident Physician

Maun.rbaral@gmail.com

ORCID: 0000-0002-5810-6751

Tel: 2038376079
Danbury Hospital,
24 Hospital Avenue
Danbury, CT, 06810, USA

Author Conflicts of Interest

No disclosures or conflicts of interest



Figure 3. Bluish-black pigmentation in her pillowcase



This is an open-access article distributed under the terms of the Creative Commons Attribution 4.0 International License (CCBY-NC-4.0). View this license's legal deed at <https://creativecommons.org/licenses/by-nc/4.0> and legal code at <https://creativecommons.org/licenses/by-nc/4.0/legalcode> for more information.

REFERENCES

1. Ghosh SK, Rudra O, Kar R, Ghosh A, Agarwal M. A curious case of blue-green discoloration in a middle-aged Indian man: Chromhidrosis. *Dermatol Online J.* 2015;21(11). [doi:10.5070/d32111029289](https://doi.org/10.5070/d32111029289)
2. Burggraaff JEC, Linthorst G, Hoogerwerf JJ. Transient Blue Skin: Pseudochromhidrosis. *Eur J Case Reports Intern Med.* 2014;1(1). [doi:10.12890/2014_000084](https://doi.org/10.12890/2014_000084)
3. BC04: Apocrine chromhidrosis of the bilateral cheeks. *Br J Dermatol.* 2021;185(S1):77. [doi:10.1111/bjd.20177](https://doi.org/10.1111/bjd.20177)
4. Ingvaldsen CA, Leegaard TM, Kravdal G, Mørk C. Infectious pseudochromhidrosis: A case report and literature review. *Acta Derm Venereol.* 2020;100(1):1-7. [doi:10.2340/00015555-3338](https://doi.org/10.2340/00015555-3338)
5. Danford BC, Crowson AN, Blalock TW. A case of generalized red sweating. *Dermatol Online J.* 2015;21(3). [doi:10.5070/d3213022250](https://doi.org/10.5070/d3213022250)